OCT patronen opticopathie

Normaal



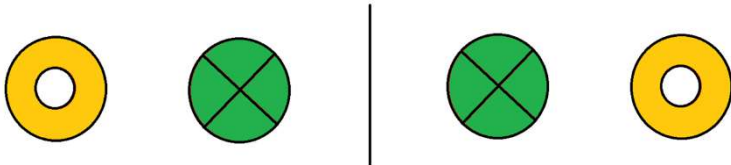

MS/idiopathische neuritis optica

Acuut:

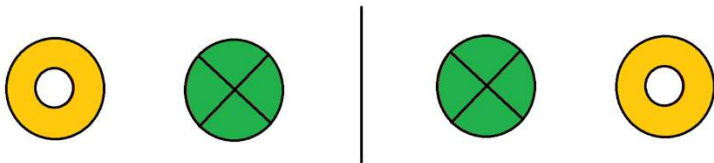

Chronisch:



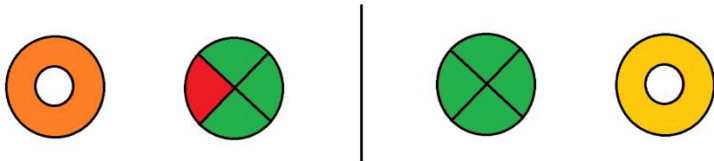

NMOSD neuritis optica

Acuut:



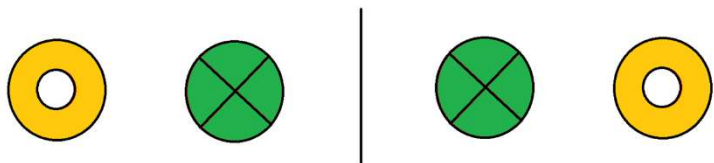

Chronisch:



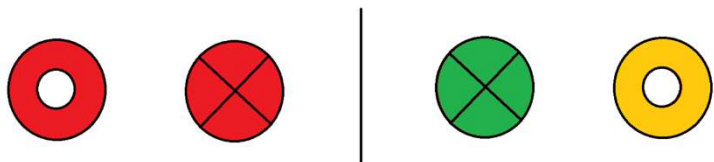

MOGAD neuritis optica en AION

Acuut:



Chronisch:



Metabool / hereditair



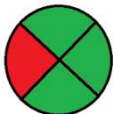

Chiasma pathologie

