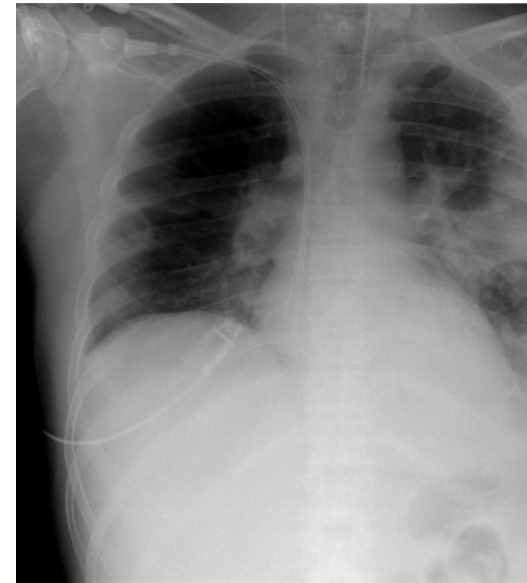
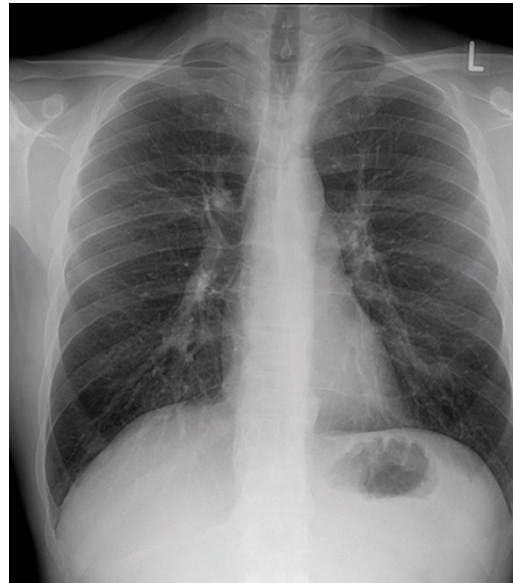
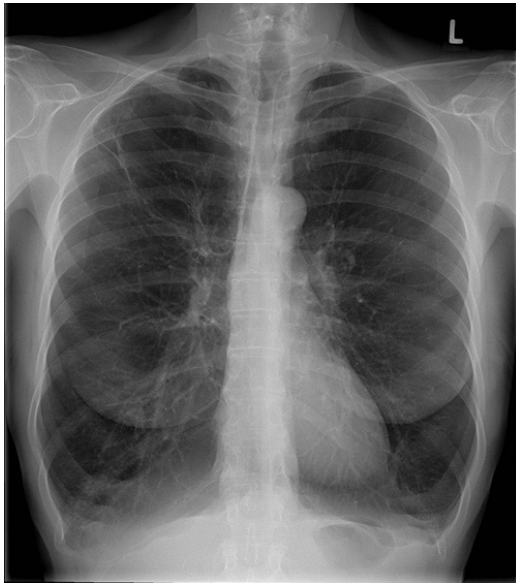




THORAXFOTO'S

Louise Urlings-Strop
Longarts-Intensivist

Reinier de Graaf
Je ziekenhuis voor het leven





RADIOLOG
EXPERT

JOUW RADIOLOGIE KENNIS BEGINT BIJ

RADIOLOGY.EXPERT

RADIOLOGY.EXPERT/NL

Alle up-to-date radiologische vakkennis op één platform, die je helpen bij het juist interpreteren en diagnosticeren van beeldend onderzoek. Radiology.expert legt op een begrijpelijke manier uit hoe je radiologische foto's en scans moet beoordelen.

MEER OVER ONS >



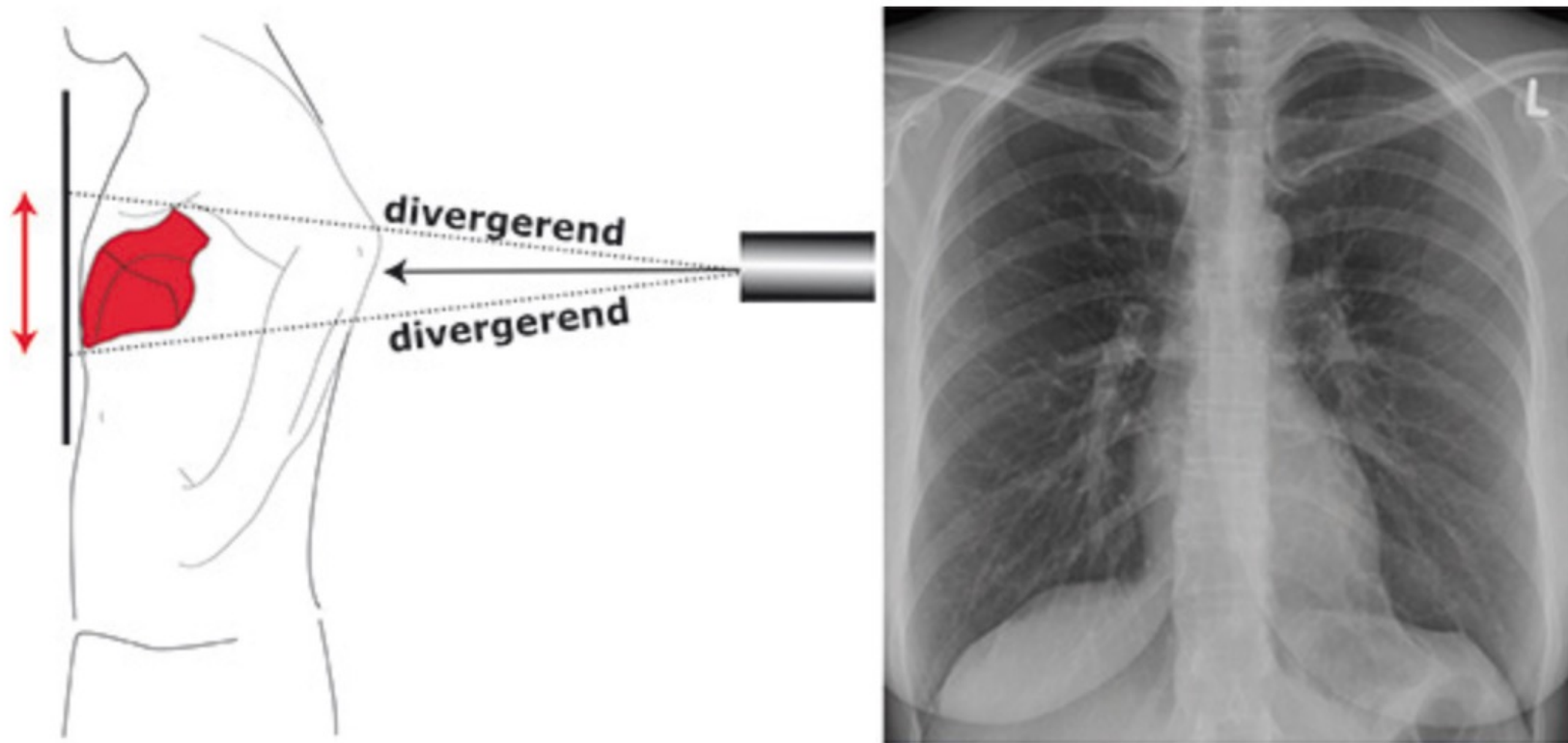

X-THORAX ZOALS HET HOORT

PA-OPNAME



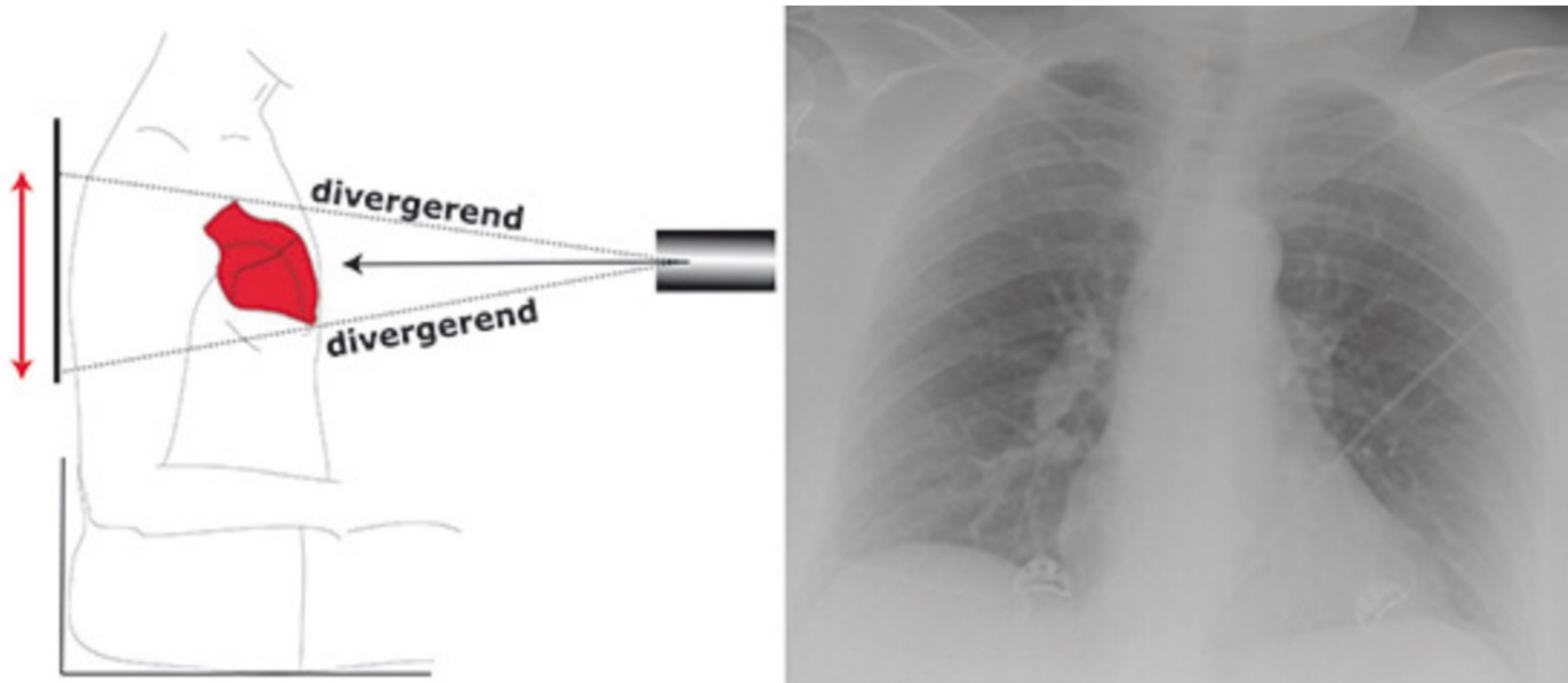

X-THORAX OP DE IC

AP-OPNAME



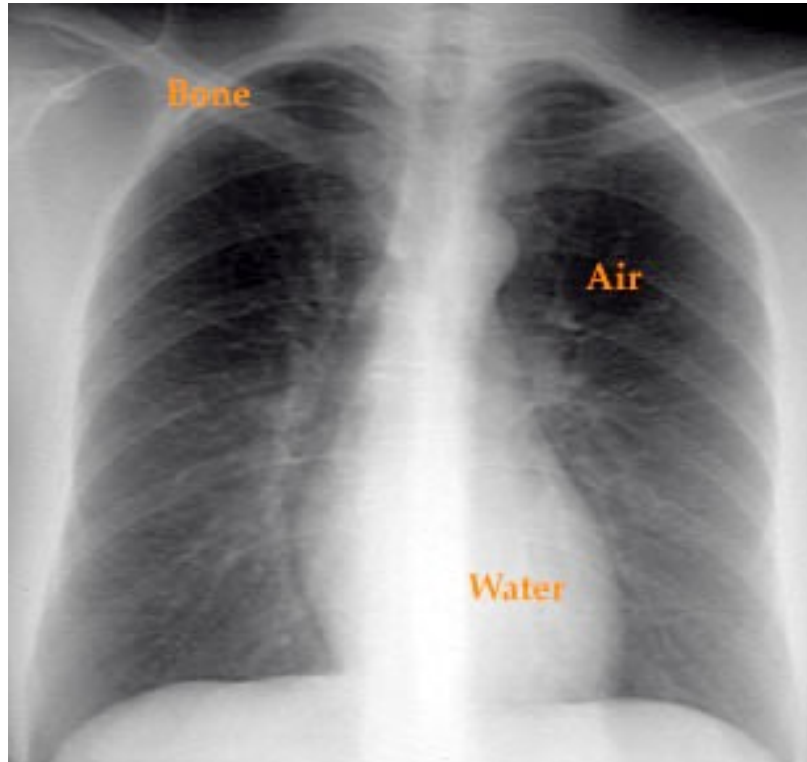

INTERPRETATIE

- Wit = veel absorptie stralen
 - Metaal
- Grijs
 - Veel vocht bevattend weefsel
 - Botten
- Zwart = weinig absorptie stralen
 - Weefsel dat lucht bevat

GOED
OM TE
WETEN

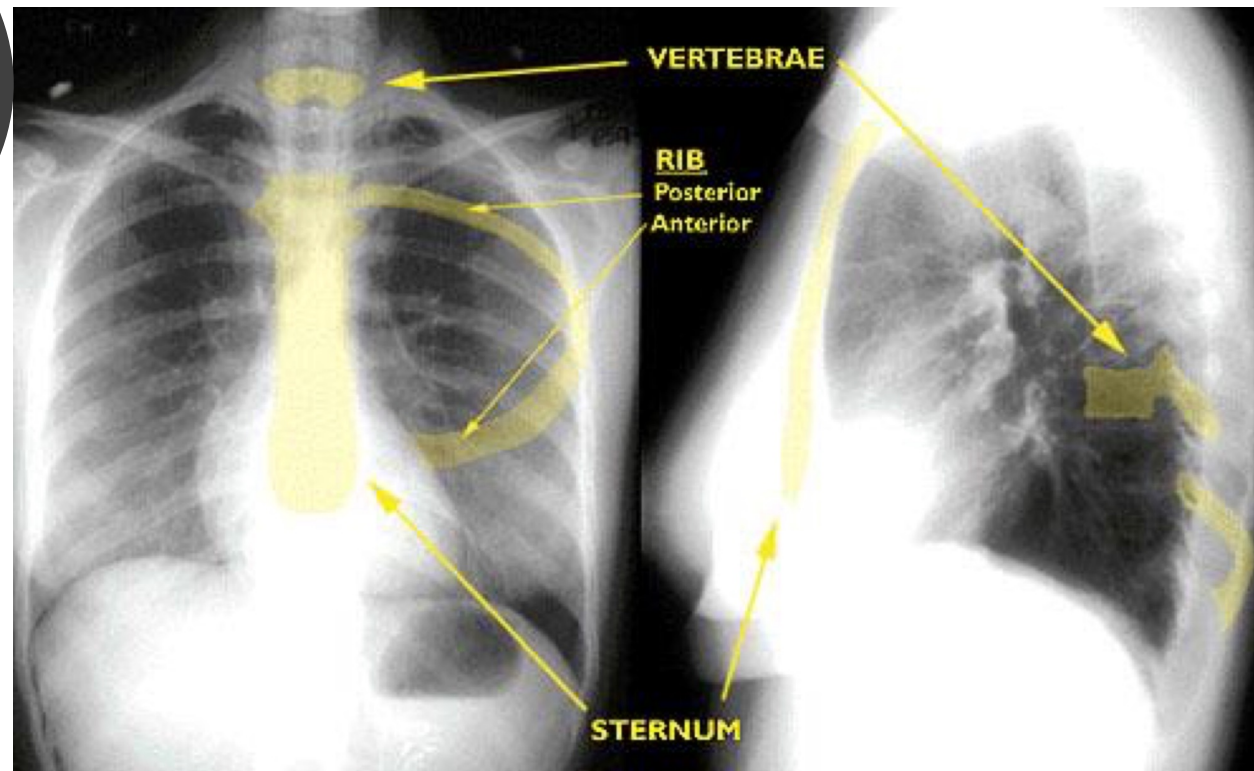

HOE ZIT HET HART?



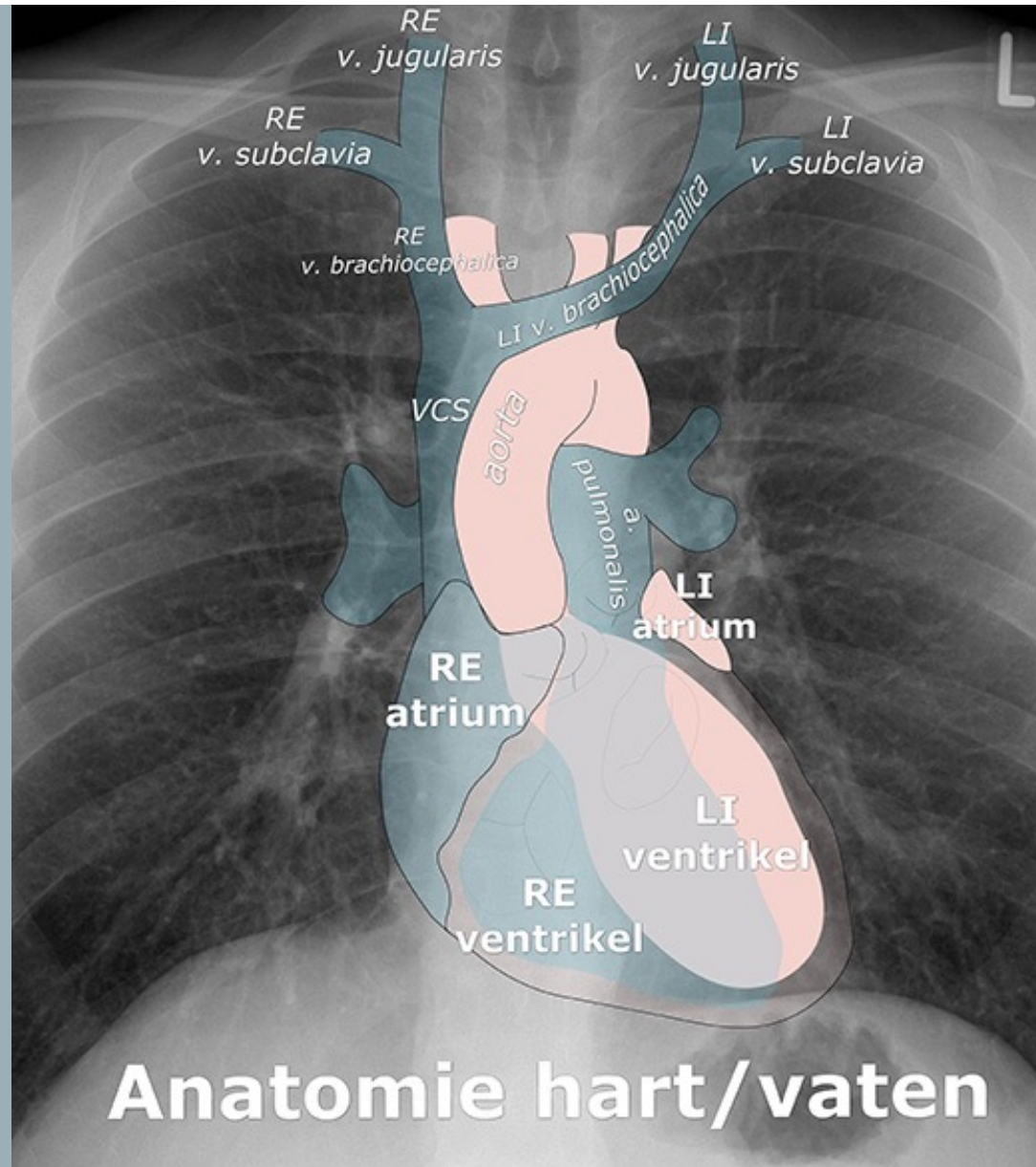

BEOORDELING

- PA/AP-opname
 - Stralengang
 - Staand, zittend, liggend
- Kwaliteit
 - Scherp, staat alles erop
 - Mate van inspiratie
- Van buiten naar binnen



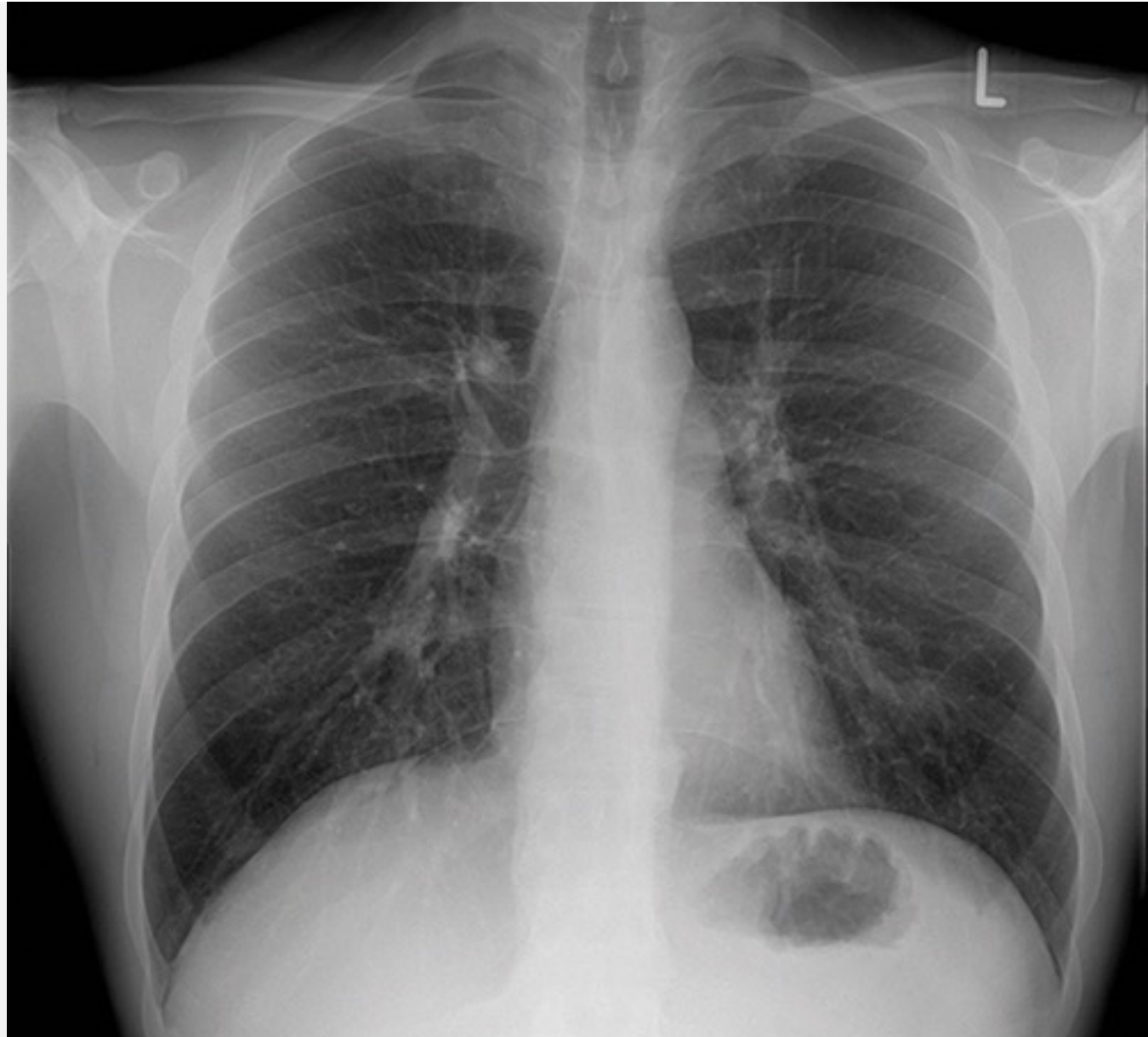

WAT IS ER TE ZIEN?

Atelectase

Infiltraat

Interstitiële longaandoeningen

Hartfalen

Pleuravocht

Emfyseem

Pneumothorax

Atelectase



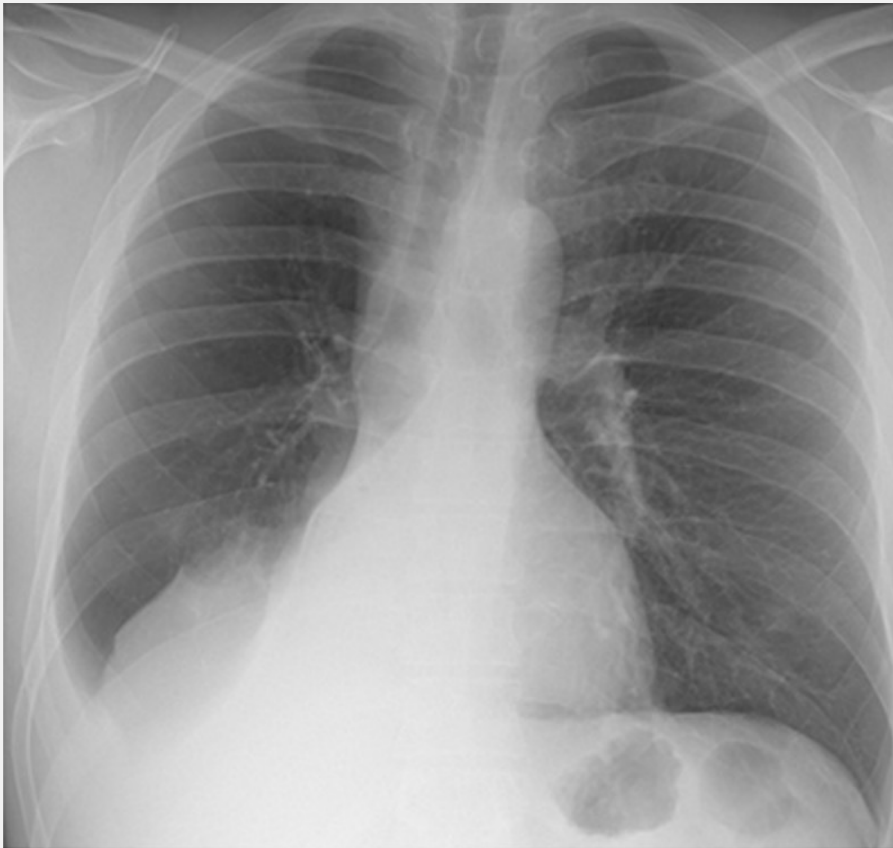

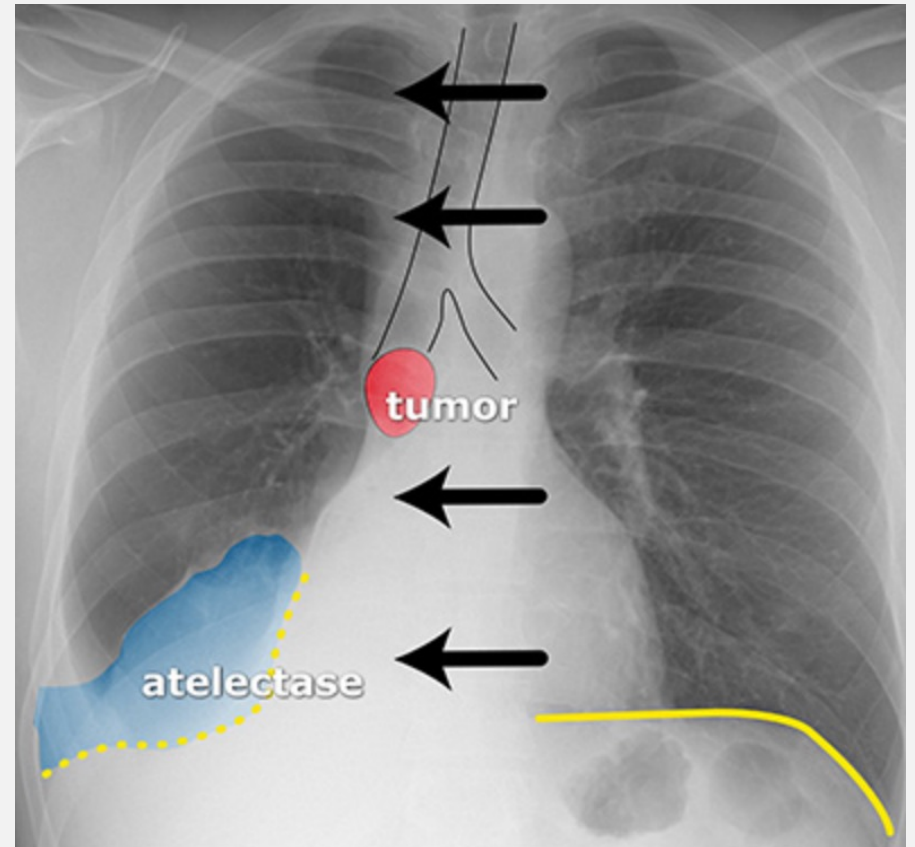

Infiltraat



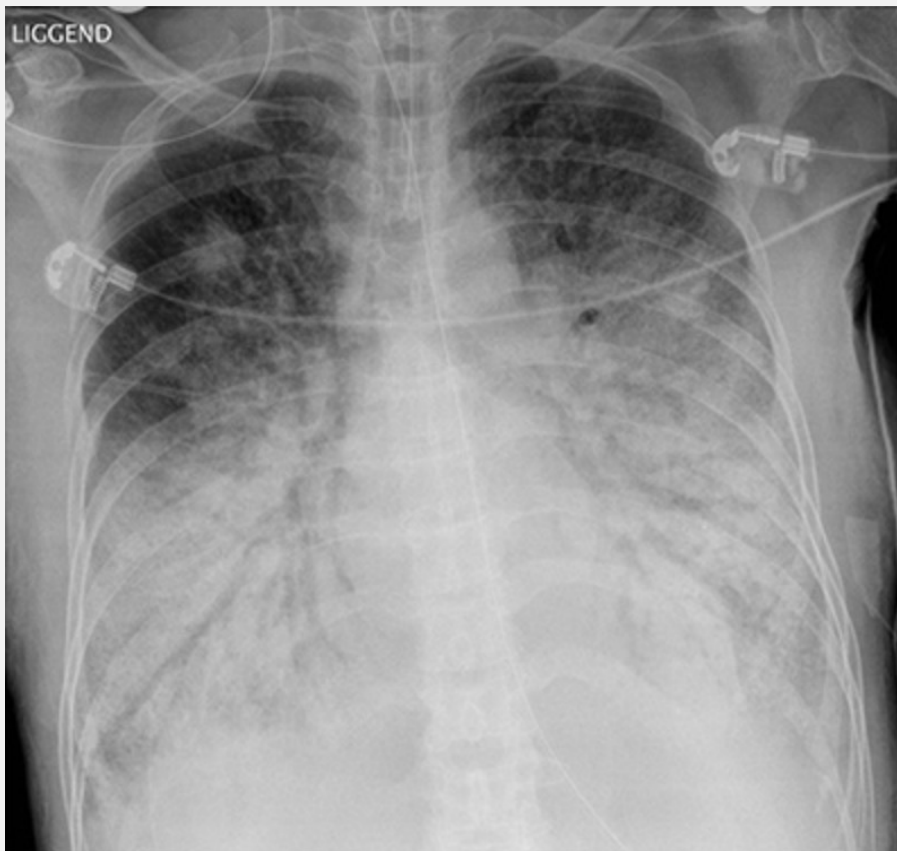

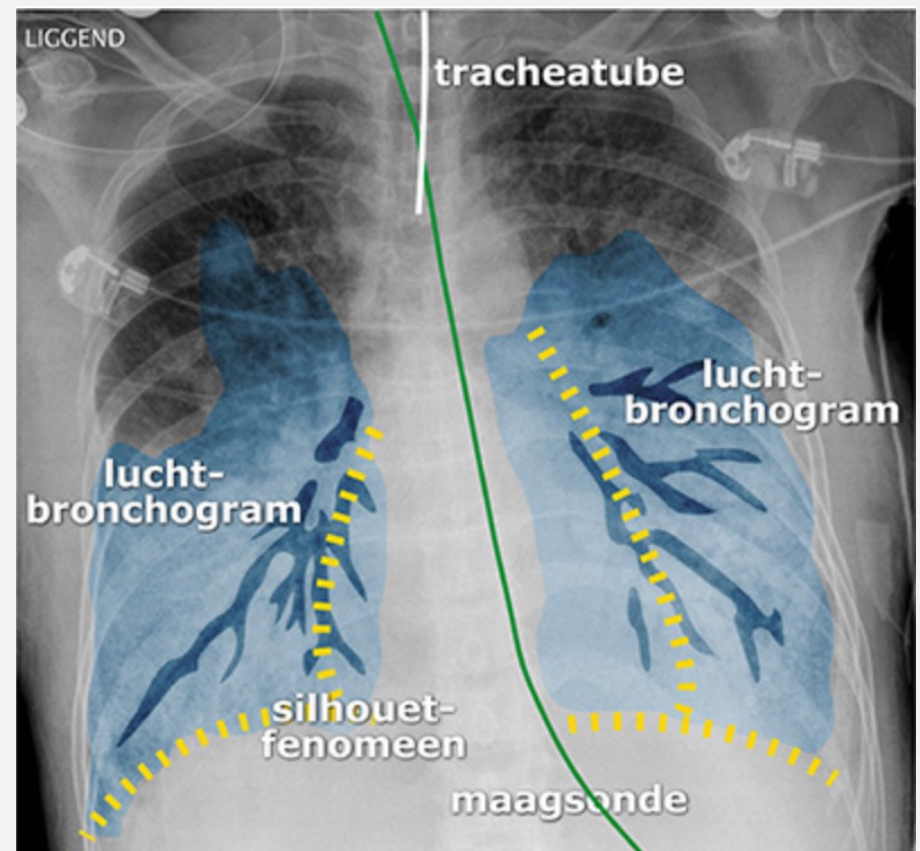

Interstitiële longaandoeningen



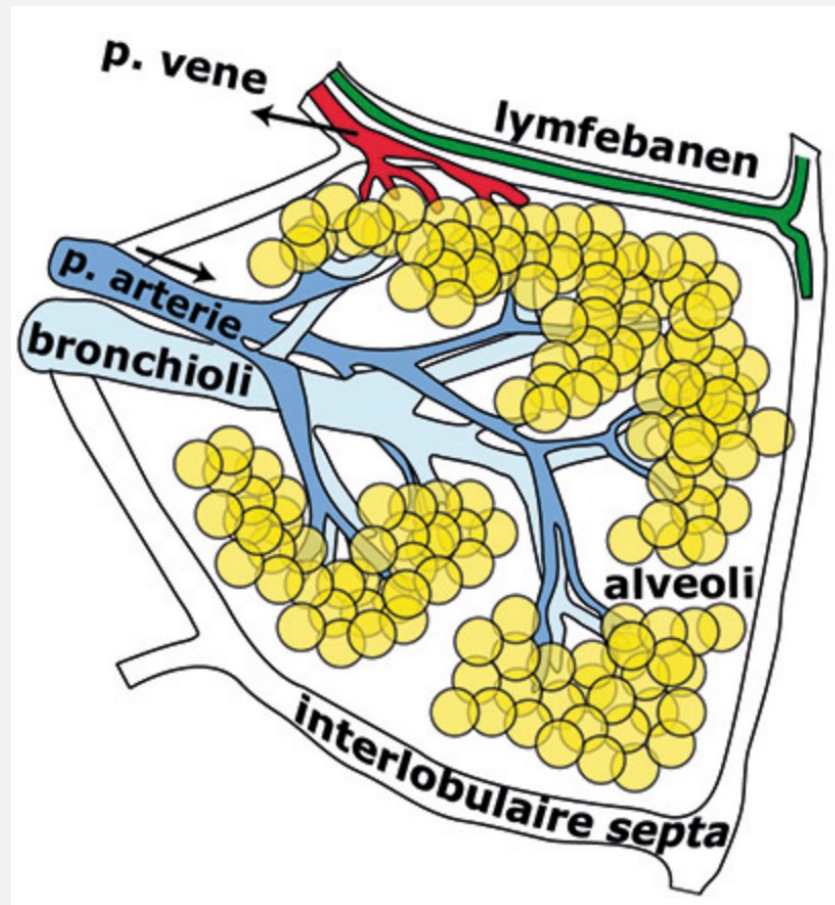

Interstitiële longaandoeningen



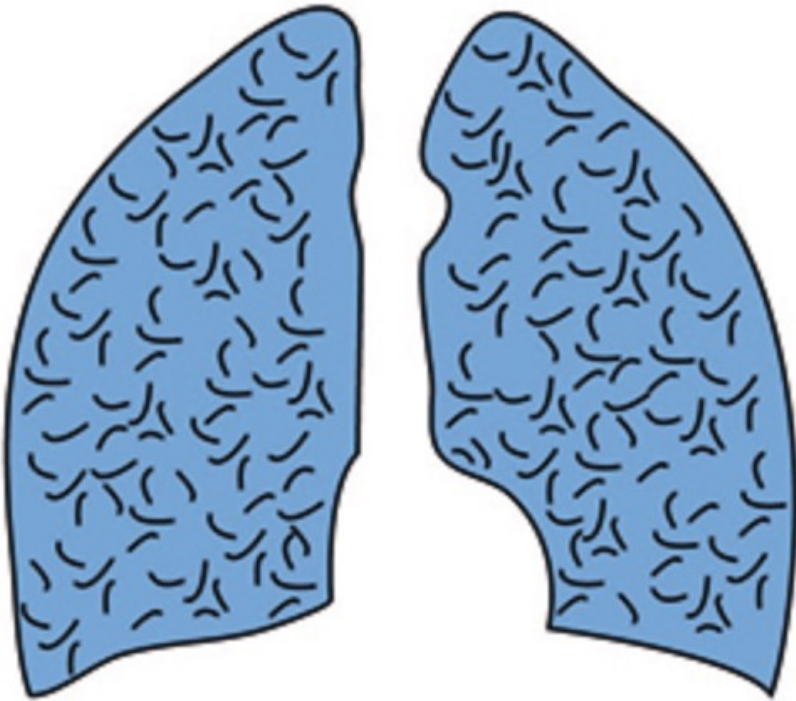

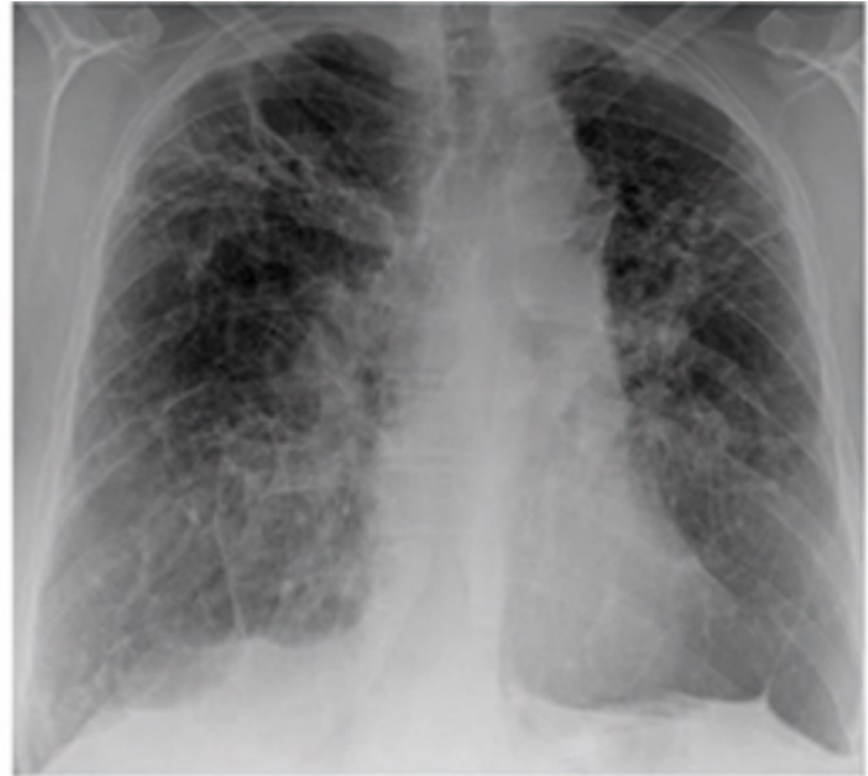

Interstitiële longaandoeningen



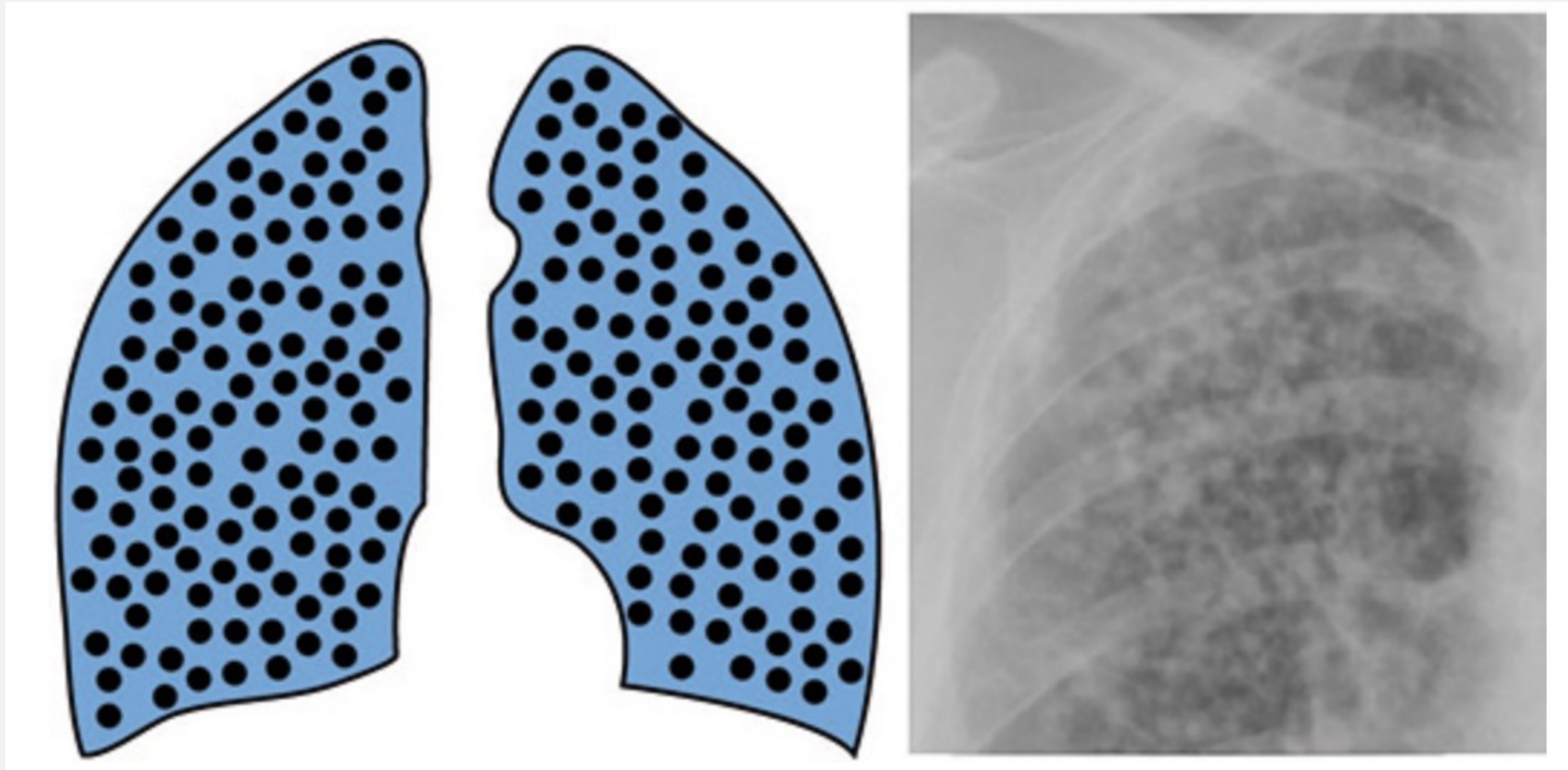

Hartfalen



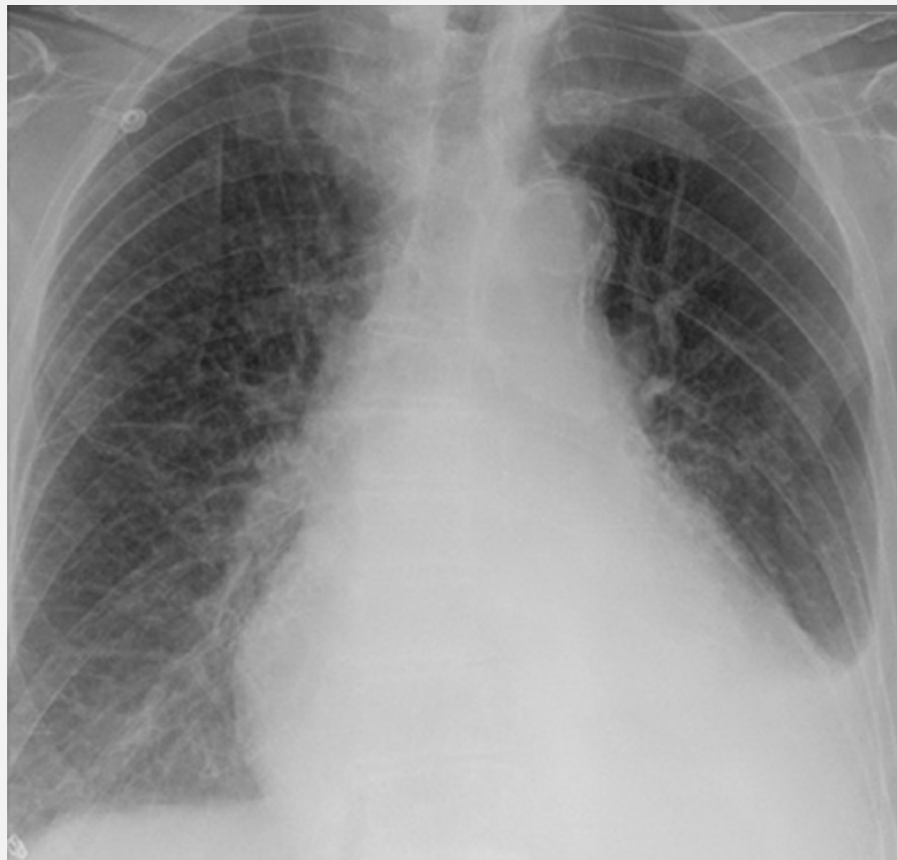

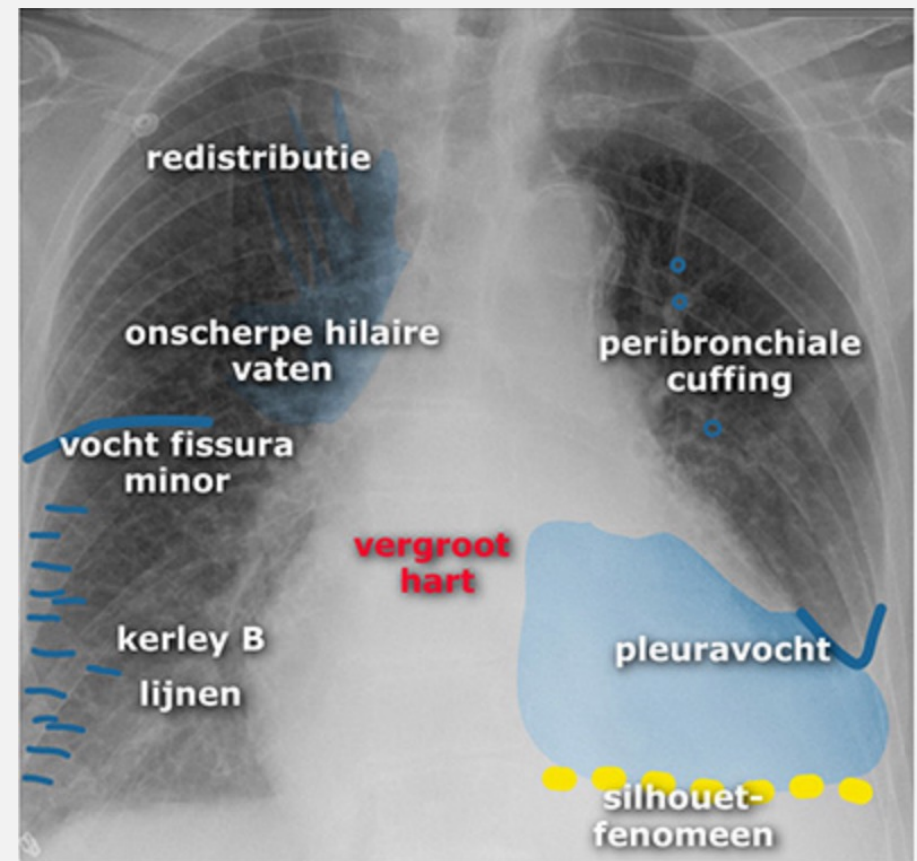

Pleuravocht



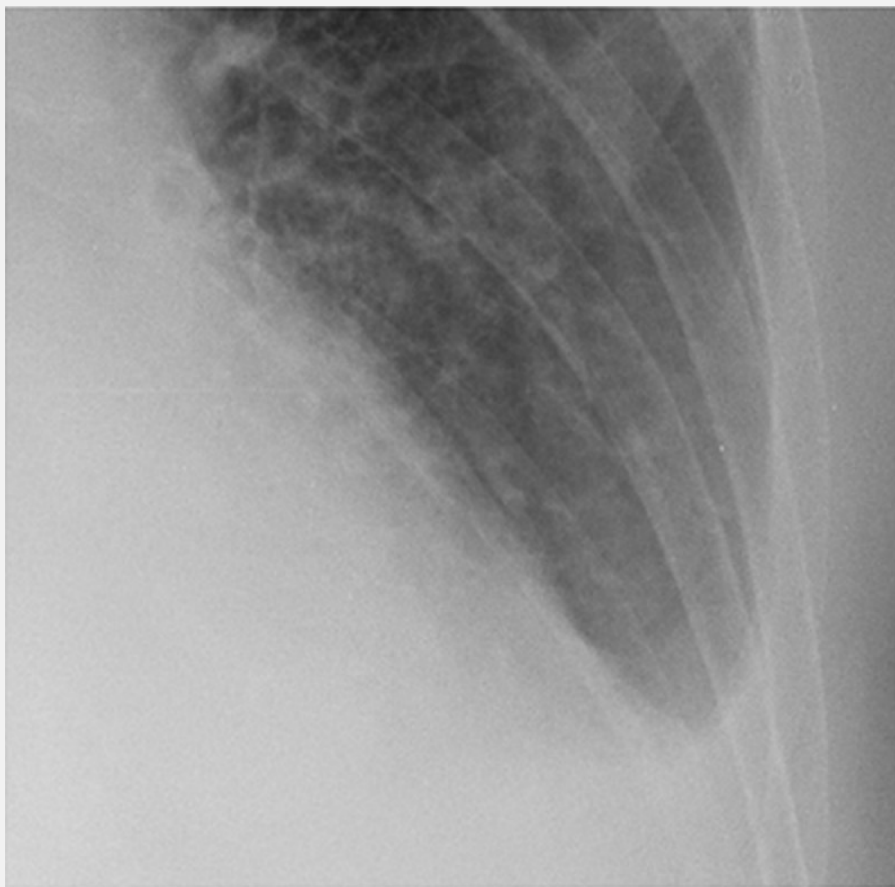

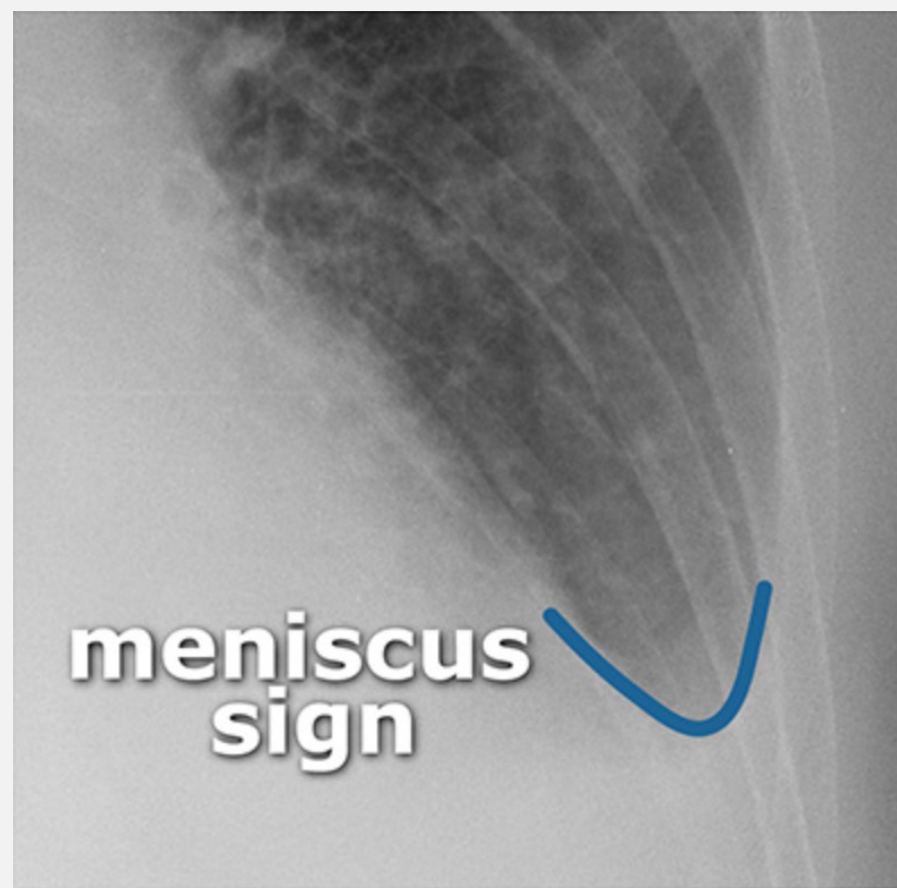

Pleuravocht



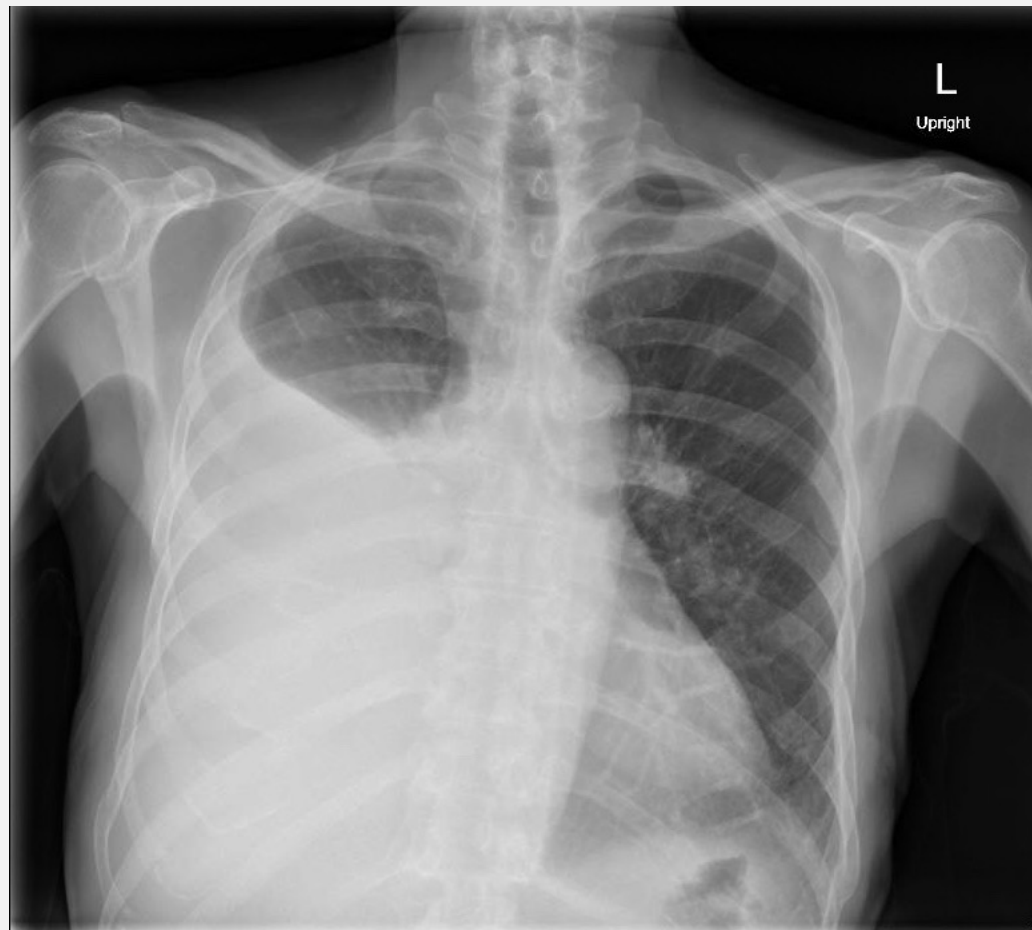

Emfyseem



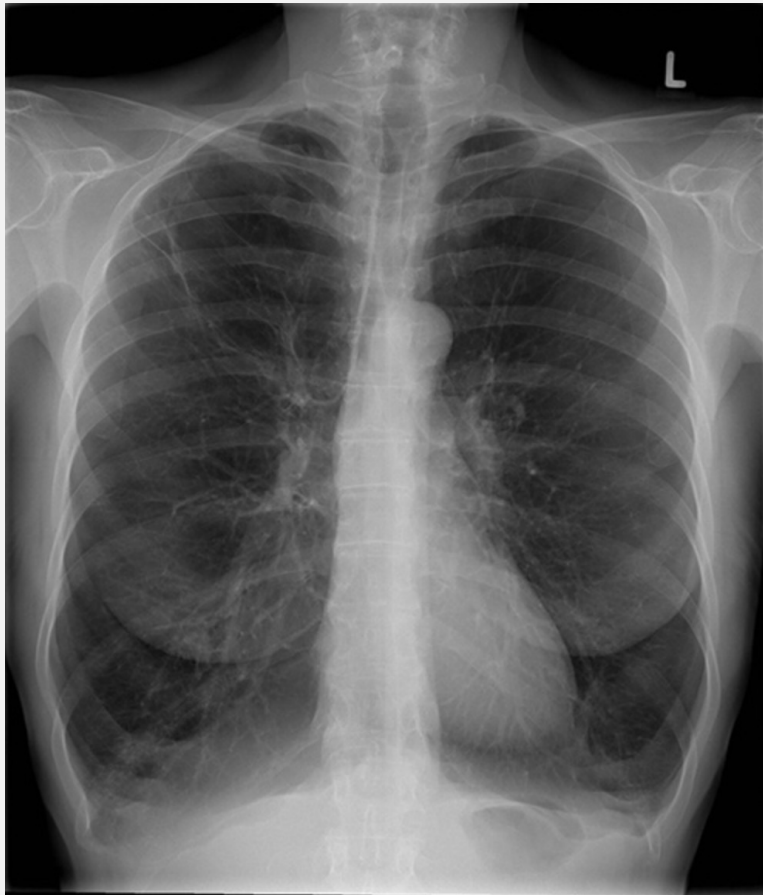

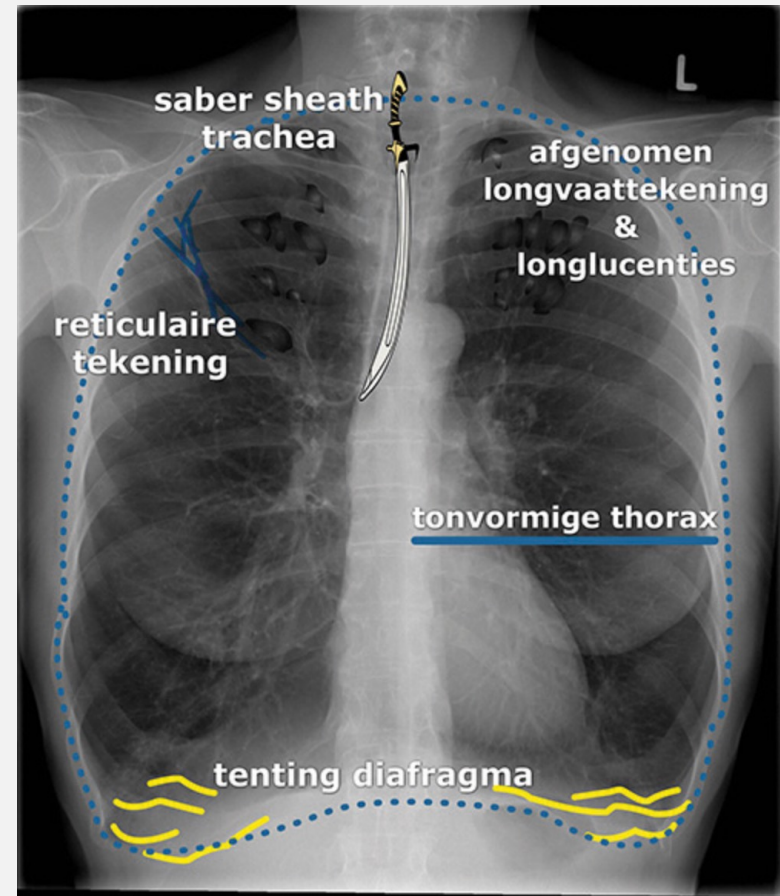

Pneumothorax



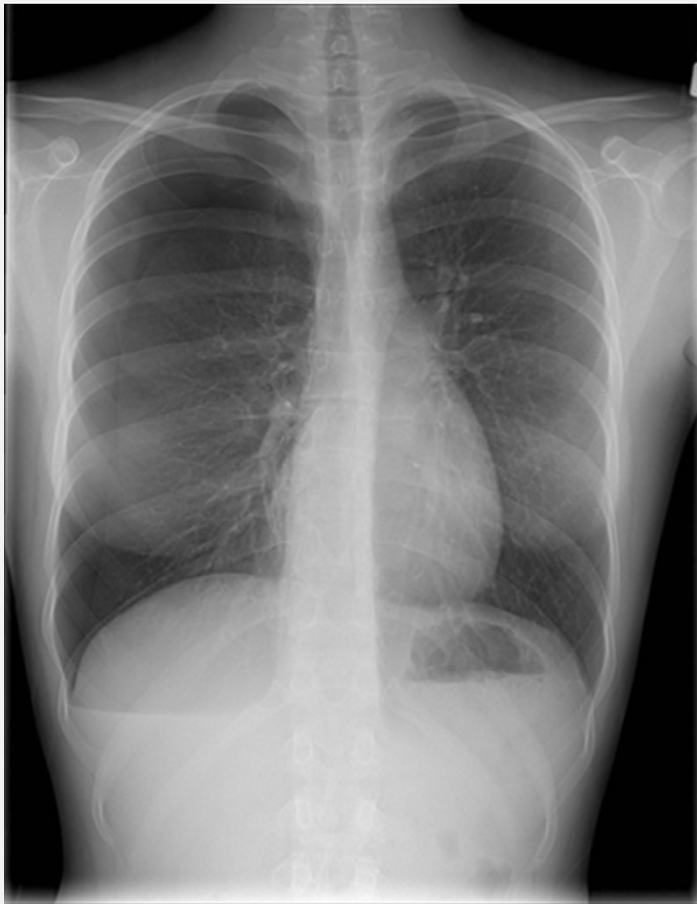

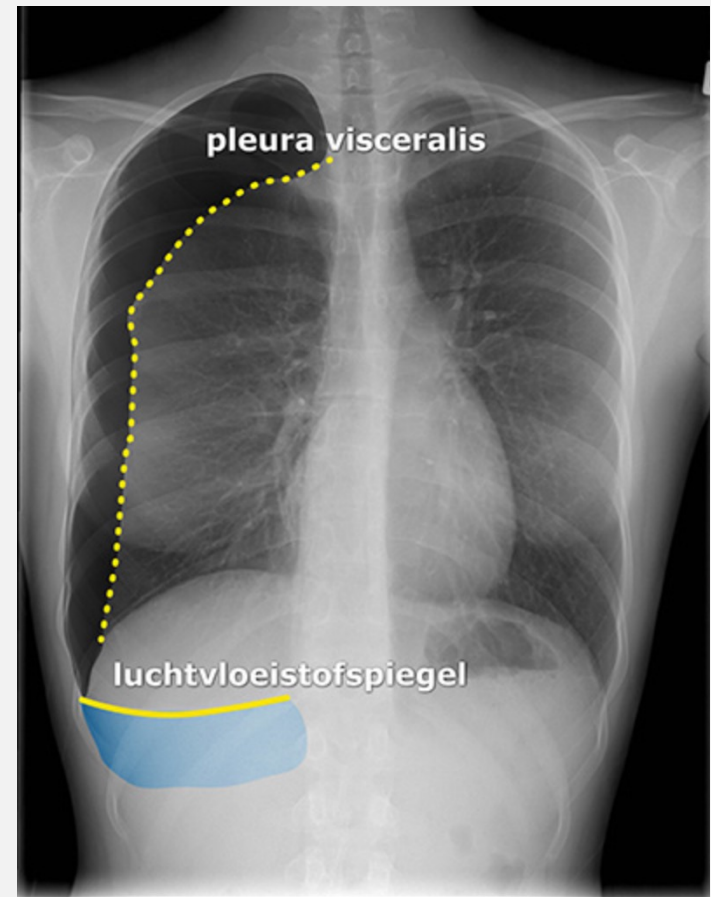

X-THORAX OP DE IC

- Altijd liggend
- Geen ademcommando
- Vaak klinische verslechtering of na interventie (intubatie, lijn, IABP, ECLS)
- Beoordeling door aanvragend arts

